MUNIRUDDIN

12/11/2021 16:00:53

45 Years Male SRINIVASA HEART CENTRE,HNK,WGL.

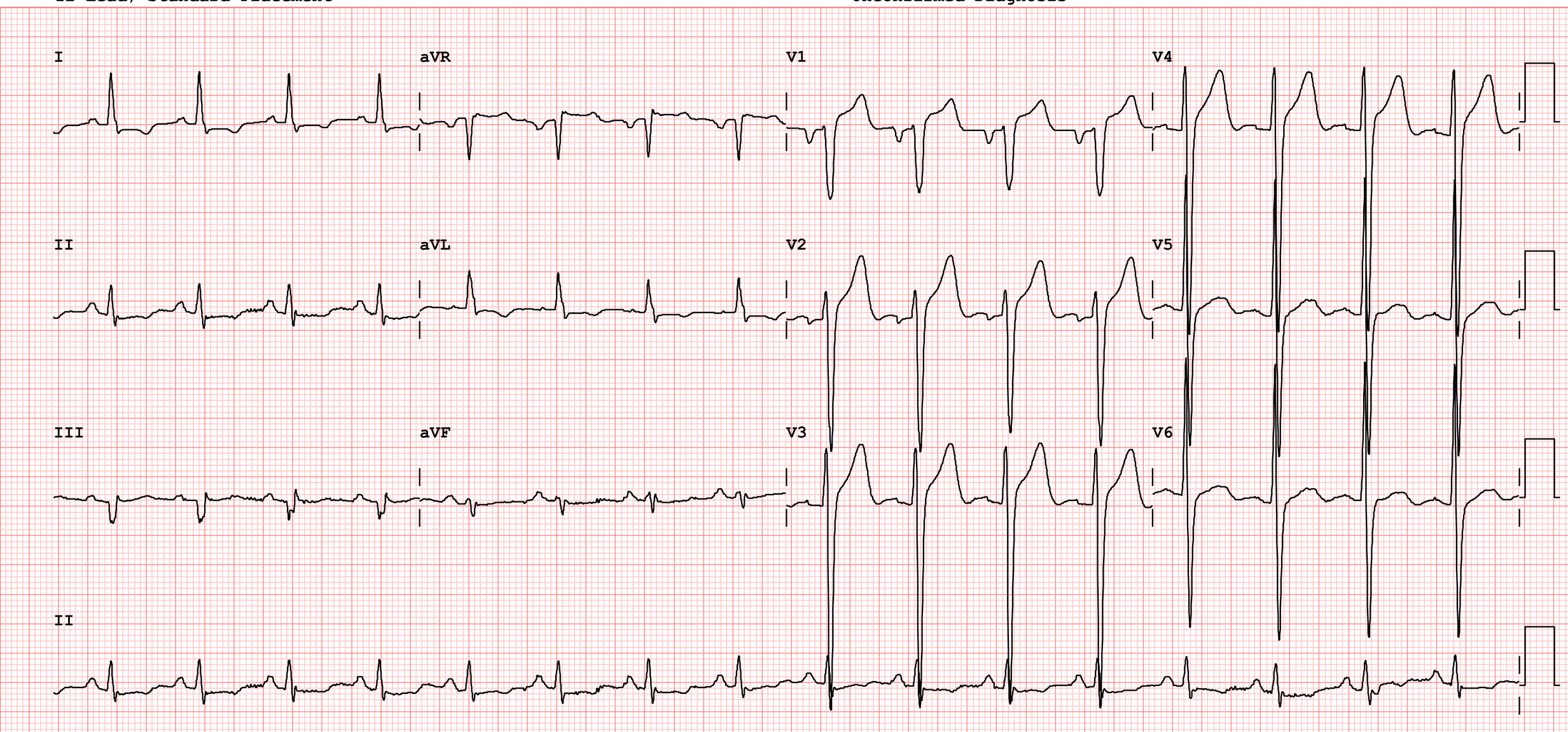
Rate	98	. SINUS RHYTHM	normal P axis, V-rate 50- 99
RR	612	. PROBABLE LEFT ATRIAL ENLARGEMENT	P >50mS, <-0.10mV V1
PR	147	. LVH WITH SECONDARY REPOLARIZATION ABNORMALITY	multi-LVH criteria, abnrm ST-T
QRSD	108	. ANTERIOR INFARCT, ACUTE (LAD)	ST >0.25mV, V2-V5
QT	373		
QTcB	477		
QTcF	439		
--AXIS--			
P	61		
QRS	-3		
T	171		

- ABNORMAL ECG -

>>> Acute MI <<<

12 Lead; Standard Placement

Unconfirmed Diagnosis



Device: Speed: 25 mm/sec Limb: 10 mm/mV Chest: 10.0 mm/mV

F 60~ 0.15-150 Hz

100B CL P?